

## EMC 451 Advanced ECG Interpretation

### The Normal 12 Lead ECG

EMC 451: The Normal 12 Lead ECG

1

---



---



---



---



---



---



---



---



---



---



---



---

## Unit Objectives

Upon completion of this unit, the student will be able to:

- Describe the “views” of the 12 lead ECG.
- Describe the sections of the 12 lead ECG printout.
- Identify the QRS morphologies of the normal ECG.
- Identify the R wave progression of the normal ECG.

EMC 451: The Normal 12 Lead ECG

2

---



---



---



---



---



---



---



---



---



---



---



---

## Lead Groups

I	aVR	V1	V4
II	aVL	V2	V5
III	aVF	V3	V6

**Limb Leads**

**Chest Leads**

EMC 451: The Normal 12 Lead ECG

3

---



---



---



---



---



---



---



---



---



---



---

---

### Inferior Wall

- II, III, aVF  
– Left Leg

I	aVR	V1	V4
II	aVL	V2	V5
III	aVF	V3	V6



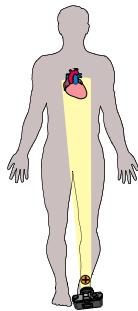

EMC-451: The Normal 12 Lead ECG

4

---

---

---

---

---

---

---

---

---

---

---

---

### Inferior Wall



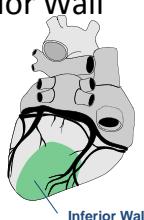

I	aVR	V1	V4
II	aVL	V2	V5
III	aVF	V3	V6

EMC-451: The Normal 12 Lead ECG

5

---

---

---

---

---

---

---

---

---

---

---

---

### Lateral Wall

- I and aVL  
– Left Arm

I	aVR	V1	V4
II	aVL	V2	V5
III	aVF	V3	V6



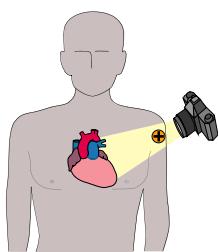

EMC-451: The Normal 12 Lead ECG

6

---

---

---

---

---

---

---

---

---

---

---

---

## Lateral Wall

- V5 and V6
    - Left lateral chest



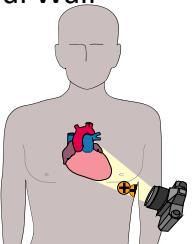

I	aVR	V1	V4
II	aVL	V2	V5
III	aVF	V3	V6

EMC 451: The Normal 12 Lead ECG

7

---

---

---

---

---

---

---

## Lateral

- I, aVL, V5, V6



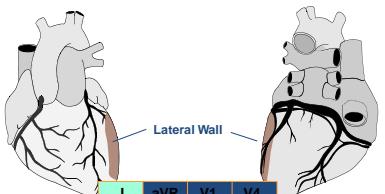

I	aVR	V1	V4
II	aVL	V2	V5
III	aVF	V3	V6

EMC 451: The Normal 12 Lead ECG

8

---

---

---

---

---

---

## Anterior Wall

- V3, V4
    - Left anterior chest



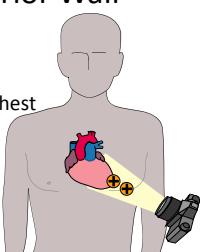

I	aVR	V1	V4
II	aVL	V2	V5
III	aVF	V3	V6

EMC 451: The Normal 12 Lead ECG

9

---

---

---

---

---

---

---

### Anterior Wall

- V3, V4



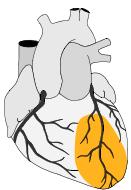

I	aVR	V1	V4
II	aVL	V2	V5
III	aVF	V3	V6

EMC-451: The Normal 12 Lead ECG

10

---

---

---

---

---

---

---

---

---

---

---

---

### Septal Wall

- V1, V2
- Along sternal borders



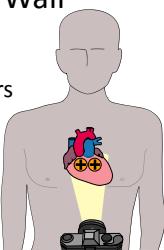

I	aVR	V1	V4
II	aVL	V2	V5
III	aVF	V3	V6

EMC-451: The Normal 12 Lead ECG

11

---

---

---

---

---

---

---

---

---

---

---

---

### Septal

- V1,V2



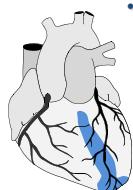

I	aVR	V1	V4
II	aVL	V2	V5
III	aVF	V3	V6

EMC-451: The Normal 12 Lead ECG

12

---

---

---

---

---

---

---

---

---

---

---

---

## AMI Localization

Anterior: V3, V4  
Septal: V1, V2  
Inferior: II, III, AVF  
Lateral: I, AVL, V5, V6

I	aVR	V1	V4
II	aVL	V2	V5
III	aVF	V3	V6

EMC-451: The Normal 12 Lead ECG

13

---

---

---

---

---

---

---

---

---

---

---

---

## The 12 Lead Printout

RYTHM STRIP: II  
25 mm/sec; 1 cm/mV

EMC-451: The Normal 12 Lead ECG

14

---

---

---

---

---

---

---

---

---

---

---

---

## QRS Orientation of the Normal 12 Lead

EMC-451: The Normal 12 Lead ECG

15

---

---

---

---

---

---

---

---

---

---

---

---



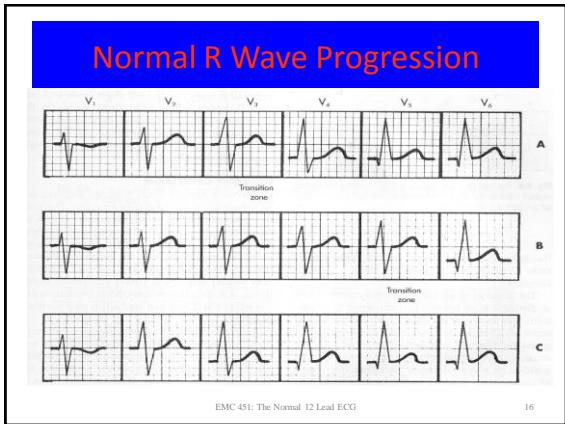

EMC-451: The Normal 12 Lead ECG

16

---

---

---

---

---

---

---